

Bisphosphonate-

Associated Osteonecrosis:

Experiences in a Private Practice

an ADA CERP Recogniz

Authored by Michael Z. Marder, DDS, and Robert W. Marder, DMD

Upon successful completion of this CE activity 1 CE credit hour may be awarded

A Peer-Reviewed CE Activity by





Approved PACE Program Provider FAGD/MAGD Credit Approval does not imply acceptance by a state or provincial board of dentistry or AGD endorsement. June 1, 2006 to May 31, 2009 AGD Pace approval number: 309062

Opinions expressed by CE authors are their own and may not reflect those of Dentistry Today. Mention of specific product names does not infer endorsement by Dentistry Today. Information contained in CE articles and courses is not a substitute for sound clinical judgment and accepted standards of care. Participants are urged to contact their state dental boards for continuing education requirements.



LEARNING OBJECTIVES:

After reading this article, the individual will learn:

- oral clinical presentation of bisphosphonate-associated osteonecrosis (BON)
- a possible treatment of BON using a chlorine dioxidecontaining mouthwash.

ABOUT THE AUTHOR



Dr. Robert W. Marder is an Assistant Clinical Professor of Dental Medicine at the Columbia University College of Dental Medicine, New York, NY. He can be reached at (845) 634-3868.



Dr. Michael Z. Marder is a Clinical Professor of Dental Medicine and Director of Clinical Cancer Training at the Columbia University College of Dental Medicine, New York, NY. He can be reached at (212) 265-8291 or

mzm2@columbia.edu.

Acknowledgment: The authors would like to thank Douglas McAndrew for his technical assistance.

INTRODUCTION

Bisphosphonate-associated osteonecrosis (BON) is a new and enigmatic disorder that has thus far eluded both pathogenic explanation and consistent, successful treatment. Its occurrence is related to the use of bisphosphonates that are ad-ministered both orally and intravenously. The prevalence of BON is substantially greater with the use of intravenously administered drugs.¹ Oral bisphosphonates such as alendronate (Fosamax [Merck]) and risedronate (Actonel [Procter & Gamble Pharmaceuticals, Sanofi-Aventis Group]) are em-ployed to treat osteoporosis. Intravenously administered bisphosphonates reduce hyper-calcemia and bone metastases associated with certain solid tumors as well as lysis of bone in multiple myeloma and Paget's disease of bone.² These medications are essential to preserve patients' lives as well as quality of life.

BON was first described as a pathologic entity of the jaws in 2003³ and has been extensively reported in the literature.² The main initiating factor for BON ap-pears to be dental trauma or oral infection; however, the condition may also arise spontaneously. While several types of therapy for BON have been proposed, regular dental maintenance and preventive dental treatment prior to bisphosphonate administration are now the basis of preventive strategy. The intent is to avoid oral infection and the need for subsequent surgical procedures.

We present our experience with 4 patients in a private dental practice who presented with clinically diagnosed BON. It is emphasized that the therapeutic outcomes presented should be regarded as anecdotal, since the evaluation of treatment was not based on a controlled clinical trial. Presently, treatment is reported only occasionally, and a treatment protocol is not established. This is a case series, and further investigation of different treatment methods is needed.

PATIENT NO. 1

A 60-year-old male presented on July 11, 2002, with extensive caries, periodontitis, and pain associated with tooth No. 18. His medical history revealed that he was being treated for prostate cancer with bone, lymph node, and liver metastases as revealed by CT and bone scans. Therapy in-cluded intravenous zoledronate (Zometa [Novartis]) along with 3 other antineoplastic medications that included carboplatin (Paraplatin [Bristol-Myers Squibb]), etoposide (VePesid [Bristol-Myers Squibb]), and docetaxel (Taxotere [Sanofi-Aventis]). It was determined that tooth No. 18 was not ame-nable to treatment and was



Continuing Education

Bisphosphonate-Associated Osteonecrosis: Experiences in a Private Practice

subsequently extracted on July 16, 2002. Healing progressed uneventfully. On October 17, 2002, the patient returned for treatment and complained of a painful and sharp area that was "cutting his tongue." Clinical examination revealed a 1 x 3-mm exposure of bone along the left mylohyoid ridge in the area of the extraction (Figure 1). Under local anesthesia the bone was smoothed and an antibiotic (Augmentin [Glaxo-SmithKline]) was administered. The lesion did not resolve. From October 17, 2002, to November 6, 2003, his last visit (and also around the time of the first report of BON in the literature²), the osteonecrotic area enlarged to approximate-ly 10 x 35 mm (Figure 2), remained painful, and did not respond to antibiotic therapy. The patient died 9 months later.

PATIENT NO . 2

An 80-year-old female presented on August 17, 2005, for a routine dental visit. Clinical examination revealed a 2-mmdiameter ul-ceration on the left side of the posterior lobe of a large torus palatinus. The patient was not in pain and was unaware of the lesion. She was told to return in 2 weeks for a re-examination of the lesion, or sooner if symptoms developed. Because the area continued to be asymptomatic, the patient assumed that it had healed and did not return until January 11, 2006, for her next routine dental visit. By this time there was a painless exposure of bone that involved almost the entire distal lobe of the torus (Figure 3).

When questioned, the patient revealed that she had been taking alendronate for the previous 5 years (but had not informed the office as part of the medical history/ medication periodic updates). Previous dental surgical experience included ex-tractions of teeth No. 30 in 1998 and No. 4 in 1999 with subsequent implant placement, and endodontic treatment of tooth No. 3 in March 2004. On August 17, 2005, the patient was instructed to rinse with a phosphate buffer-stabilized 0.1% chlorine dioxide-containing mouthwash (CloSYS II [Rowpar Pharmaceuticals]) for 30 seconds 3 to 4 times a day until further notice. On June 30, 2006, the patient reported, "A piece of bone fell off of the roof of my mouth," which was likely exfoliation of a sequestrum. A clinical examination on August 17, 2006, revealed that the area was, and remains as of this writing,

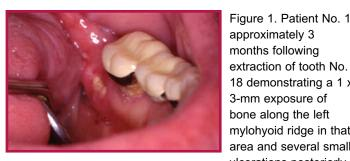

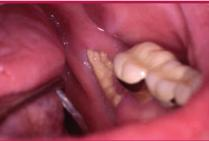

approximately 3 months following extraction of tooth No. 18 demonstrating a 1 x 3-mm exposure of bone along the left mylohyoid ridge in that area and several small ulcerations posteriorly.

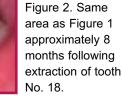

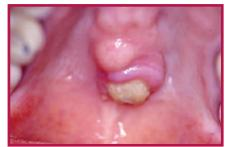

Figure 3. Bone exposure and tissue inflammation of the distal one third of the palatal torus (January 11, 2006).

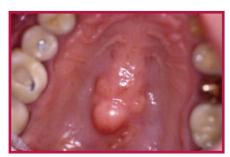

Figure 4. Complete soft-tissue healing (August 17, 2006).

completely healed (Figure 4).

This patient and all subsequently described patients have been instructed to continue using this mouthwash indefinitely.

PATIENT NO. 3

An 83-year-old female presented on February 27, 2006, for routine dental care. Clinical examination revealed

dental control today.com

Continuing Education

Bisphosphonate-Associated Osteonecrosis: Experiences in a Private Practice

2 small, painless ulcerations of 2 months' duration along the right mylohyoid ridge in the area of tooth No. 30. Her medical history revealed high blood pressure, atherosclerosis, and the surgical removal of 2 toes on one foot due to gangrene in 1980. She had been taking alendronate from July 2002 to September 2005. Her dental surgical history revealed that in April 2002 tooth No. 31 had been extracted. Previously, in July 1997 tooth No. 27 was removed, as was a failed implant in the area of tooth No. 29. Subsequently, 3 implants were placed in the area of teeth Nos. 28, 29, and 30. On March 23, 2006, clinical examination revealed the presence of a 3.5-mm-diameter area of asymptomatic, ex-posed bone (Figure 5). On July 17, 2006, the patient was instructed to rinse for 30 seconds with a chlorine dioxide mouthwash 3 to 4 times a day. By October 9, 2006, the lesion was mostly healed and the patient reported that the "area felt smoother." On November 11, 2006, this area ap-peared inflamed and was tender; however, the clinical examination did not reveal any exposed bone. On December 18, 2006, a 1.0 x 1.5-mm portion of exposed bone was present. A 4-mm-diameter spicule of bone was removed on January 3, 2007, from the right mylohyoid ridge and was identified histologically as "necrotic bone." On January 31, 2007, another small seques-trum was removed from the same area, and by June 25, 2007, the tissue had (and remains) completely healed (Figure 6).

PATIENT NO. 4

A 79-year-old female was referred to our practice on October 12, 2006, for the diagnosis of an ulcerated area on a torus palatinus. Clinical examination revealed a deep ulcer and a 3-mm-diameter bone exposure with surrounding inflammation and mild discomfort of more than 3 weeks' du-ration (Figure 7). She had been prescribed alendronate in 1998 for 6 years, was taken off the drug for 1 year, and had then resumed this medication approximately 18 months before the examination. Her history did not reveal any dental surgical procedures within a 10-year period. The patient was instructed to rinse for 30 seconds with a chlorine dioxide mouthwash 3 to 4 times a day until instructed otherwise. On No-vember 11, 2006, the patient

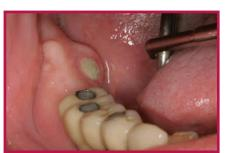

Figure 5. Bone exposure along the right mylohyoid ridge (March 23, 2006).

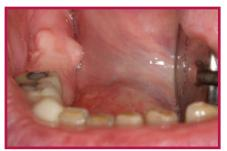

Figure 6. Complete soft-tissue healing (June 25, 2007).

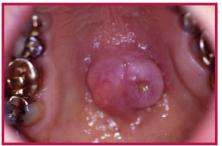

Figure 7. Bone exposure and tissue inflammation of the palatal torus of more than 3 weeks' duration (October 12, 2006).

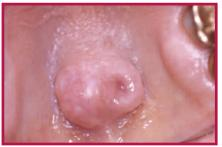

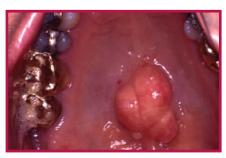

Figure 8. Absence of tissue inflammation and healing of the palatal gingival tissue (November 20, 2006).

Figure 9. A patient was seen with a 3-mmdiameter inflamed and painful area in the middle of the tissue covering the middle lobe of the torus palatinus (July 17, 2006).



reported that she felt "something hard had fallen off" her palate. Clinical examination of her palate on November 13, 2006, revealed epithelialization of the area and no inflammation. An examination one week later revealed a depression in the mucosal tissue without bone exposure (Figure 8). Follow-up on December 18, 2006, revealed additional healing of the affected area.

DISCUSSION

Bisphosphonates are nonmetabolized analogues of pyrophosphate that localize to bone, and are internalized by and ultimately inhibit osteoclast-mediated bone resorption. Bisphosphonate concentrations in bone are maintained for years be-cause they are not metabolized. This fact may help explain why these lesions may occur after these drugs are discontinued, and why the lesions do not resolve after withdrawal of the drug. Bisphosphonates are administered orally to reduce the risk of fractures in women with osteoporosis and osteopenia. They also are used intravenously to treat Paget's disease of bone, hypercalcemia associated with malignancy, and with antineoplastic agents to treat metastatic bone lesions associated with breast cancer and multiple myeloma.⁴

Bisphosphonates are clinically effective in reducing the morbidity and mortality of various diseases, including some malignancies that affect bone. They therefore improve the quality of life and even extend life for patients so affected. While BON has been reported in more than 1,000 cases worldwide,⁵ the advantages of using these agents far outweigh discouraging their use due to the possibility of BON. By 2006, worldwide more than 190 million prescriptions had been written for oral bisphosphonates,6 and by 2005 over 2.8 million cancer patients had received the intra-venous forms of these drugs.⁷ The pres-ent strategy is directed toward preventing or minimizing BON.

The reported incidence of bisphosphonate-induced osteonecrosis ranges from 0.8% to 12% in patients receiving the intravenous form4 versus about 0.01% for oral bisphos-phonate use.⁸ Of the number of reported cases of BON, only 28 were taking oral bisphosphonates (25 alendronate, 3 residronate).⁹ In the case series reported here, patients Nos. 2, 3, and 4 (whose lesions re-

sponded to topical application of a chlorine dioxidecontaining mouthwash) had received oral alendronate for osteoporosis. In addition, the diagnosis of BON in patient No. 4 was made even though the area of exposed bone was not observed for 6 to 8 weeks.¹⁰ In this case, treatment could not be postponed to fulfill that requirement.

In addition, a fifth case was seen in our office with clinical symptoms that appeared to be consistent with BON. A 63-year-old female was referred to our practice on July 17, 2006, for diagnosis because of a slightly swollen, painful area of her torus palatinus. Clinical examination revealed a 3-mm-diameter in-flamed area of tissue in the mid-lateral area of the largest lobe of her torus palatinus of one-month duration (Figure 9). The patient was on multiple medications, including zoledronate for approximately one year, bevacizumab (Avastin [Genentech]), and letrozole (Femara [Novartis]) for the treatment of metastatic breast cancer. The patient was advised to use the chlorine dioxide mouthrinse 3 to 4 times per day. On August 2, 2006, clinical examination revealed that neither swelling, inflammation, nor sensitivity of any tissue covering the palatal torus remained. As of this writing the symptoms have not returned.

Maintaining ideal oral health is the simplest approach to prevention of BON. Some treatments for BON beyond the "stage treatment strategies" suggested by the American Association of Oral and Maxillofacial Surgeons¹ include hyperbaric oxygen therapy (HBO),¹¹ long-term antibiotic administration,¹² laser treatment with or without surgery,¹³ bone resection and autologous platelet-derived growth factors,14 and ozone plus antibiotics plus surgery.15 Anticipated problems associated with HBO may include stimulation of angiogenesis that may facilitate tumor progression. Long-term antibiotic administration may also create resistant organisms. Antibacterial mouthrinses have been suggested for both preventive and treatment purposes.¹ However, to the best of our knowledge, a phosphate buffer-stabilized 0.1% chlorine dioxidecontaining mouthwash formulation has not been proposed as a treatment approach.

Chlorine dioxide has been studied as a decontaminant for water,¹⁶ for the topical treatment of chronic atrophic candidiasis,¹⁷ for the symptomatic treatment of periodontitis,¹⁸ and for the treatment of halitosis.¹⁹⁻²¹ It is reported to be



bactericidal, fungicidal, and viricidal.²¹ It is also more biocidal and less hazardous to human health than aqueous solutions of chlorine.²¹ In a recent study²² utilizing scanning electron microscopy, the results suggested a role for microbial biofilms in the pathogenesis of BON. This is very important in attempting to explain the mechanism for the apparent success utilizing a chlorine dioxide-containing mouthwash. In addition, Fosamax has also been implicated in producing an overgrowth of Candida species.²²

Ingestion of chlorine dioxide by humans has been studied and found to be without observable systemic toxic effects.²³ When incorporated into an oral rinse formulation, chlorine dioxide demonstrated a substantial reduction in bacterial levels of S. mutans and Lactobacillus,²¹ Escherichia coli, Pseudomonas aeroginosa, Yersinia enterocolitica, Kle-bsiella pneumoniae, Streptoccus pyogenes Group A, Sal-monella typhomurium, and Bacillus subtilis.²⁴ Stabilized chlorine dioxide mouthwash does not contain alcohol, does not affect taste or cause allergic reactions, does not cause staining of teeth or tissues, and does not cause calculus formation.²³ Chlorine dioxide free radical ions do not promote development of resistant species.²³

Volatile sulfur compounds (VSC) are gases that are a by-product of bacterial putrification, and two VSC (hydrogen sulfide and methyl mercaptan [MM]) are considered primarily responsible for halitosis. More importantly, production of MM is associated with periodontal pathogens such as Bacteroides forsythus, Porphy-romonas gingivalis, Actino-bacillus actinomycetemcomitans, and Prevotella intermiedia.25 Fibroblasts exposed to MM demonstrate aberrations in collagen metabolism.26 MM can also increase the permeability of intact mucosal and gingival tissues, and thereby ultimately play a role in the pathogenesis of periodontal disease. MM is reported to act synergistically with LPS (lipo-polysaccharide) and IL-1B to increase secretion of prostag-landin E2 and collagenase, both mediators of tissue destruction and inflammation.²⁷ It can

be proposed that production of VSC such as MM may play a role in the pathogenesis of BON; however, additional investigation is required to test this possibility.

None of the patients reported here had removable dental appliances. and BON lesions appeared spontaneously for patient Nos. 2 to 4. There was no history of recent oral surgery, tissue trauma, inflammatory pulpal or periodontal disease, diabetes, or glucocorticoid therapy. This would seem to refute a recent suggestion that BON may result from a direct toxic effect of high concentrations of bisphosphonate accumulation in bone on the healing of overlying oral epithelium subsequent to oral trauma.²⁸ Also, the significance of sequestration of necrotic bone (or surgical removal of a sequestrum) that was reported for patient Nos. 2 to 4 would seem to imply that these most probably were cases of BON versus traumatically induced lesions.29

All patients were instructed to continuously use the phosphate buffer-stabilized 0.1% chlorine dioxidecontaining mouthwash, and to date none have had a recurrence or occurrence of new BON. Additionally, it should be noted that the authors' private dental practice attends to about 1,800 patient visits a year. It is primarily a general-restorative dental practice with minor surgical procedures (ie, biopsies, occasional uncomplicated extractions). The significance is the total number of patients with BON (4 to 5), which is a relatively rare disease but perhaps one whose incidence is increasing.

CONCLUSION

We have presented one case of BON in a patient who was administered intravenous bisphosphonates for cancer therapy, and 3 cases of BON in patients who were using, or had previously used, the oral form of bisphosphonates. The latter were successfully treated with the use of a phosphate buffer-stabilized 0.1% chlorine dioxide-containing mouthwash. Additional clinical research must be conducted to verify these treatment observations.





REFERENCES

- Advisory Task Force on Bisphosphonate-Re-lated Osteonecrosis of the Jaws, American As-sociation of Oral and Maxillofacial Surgeons. American Association of Oral and Maxillofacial Surgeons position paper on bisphosphonate-related osteonecrosis of the jaws. J Oral Max-illofac Surg. 2007;65:369-376.
- 2. Ruggiero SL, Drew SJ. Osteonecrosis of the jaws and bisphosphonate therapy. J Dent Res. 2007; 86:1013-1021.
- Marx RE. Pamidronate (Aredia) and zoledronate (Zometa) induced avascular necrosis of the jaws: a growing epidemic. J Oral Maxillofac Surg. 2003; 61:1115-1117.
- 4. Ruggiero SL. Bisphosphonate-related osteo-necrosis of the jaws. Compend Contin Educ Dent. 2008;29:96-105.
- 5. Coleman RE. Risks and benefits of bisphosphonates. Br J Cancer. 2008;98:1736-1740.
- American Dental Association Council on Scientific Affairs. Dental management of patients receiving oral bisphosphonate therapy: expert panel recommendations. J Am Dent Assoc. 2006;137:1144-1150. http://www.ada.org/prof/resources/topics/osteonecrosis.asp [see End-notes, citation 5]. Accessed August 15, 2008.
- United States Food and Drug Administration Oncologic Drugs Advisory Committee. Combidex briefing information. http://www.fda.gov/ohms/dockets/ac/05/briefing/2005-4095b1.htm. Published January 2005. Accessed August 15, 2008.
- 8. McLeod NM, Davies BJ, Brennan PA. Bisphos-phonate osteonecrosis of the jaws: an increasing problem for the dental practitioner. Br Dent J. 2007;203:641-644.
- Brooks JK, Gilson AJ, Sindler AJ, et al. Osteo-necrosis of the jaws associated with use of risedronate: report of 2 new cases. Oral Surg Oral Med Oral Pathol Oral Radiol Endod. 2007; 103:780-786.
- Bilezikian JP. Osteonecrosis of the jaw do bisphosphonates pose a risk? N Engl J Med. 2006; 355:2278-2281.
- Freiberger JJ, Padilla-Burgos R, Chhoeu AH, et al. Hyperbaric oxygen treatment and bisphosphonate-induced osteonecrosis of the jaw: a case series. J Oral Maxillofac Surg. 2007; 65:1321-1327.
- Montebugnoli L, Felicetti L, Gissi DB, et al. Bisphosphonateassociated osteonecrosis can be controlled by nonsurgical management. Oral Surg Oral Med Oral Pathol Oral Radiol Endod. 2007;104:473-477.
- Vescovi P, Merigo E, Meleti M, et al. Nd:YAG laser biostimulation of bisphosphonate-associated necrosis of the jawbone with and without surgical treatment. Br J Oral Maxillofac Surg. 2007; 45:628-632.
- 14. Adornato MC, Morcos I, Rozanski J. The treatment of

bisphosphonate-associated osteonecrosis of the jaws with bone resection and autologous platelet-derived growth factors. J Am Dent Assoc. 2007;138:971-977.

- Petrucci MT, Gallucci C, Agrillo A, et al. Role of ozone therapy in the treatment of osteonecrosis of the jaws in multiple myeloma patients. Hema-tologica. 2007;92:1289-1290.
- Chlorine dioxide as an agent for optimization of drinking water preparation [in Russian]. Gig Sanit. Nov-Dec 2007;(6):11-13.
- 17. Mohammad AR, Giannini PJ, Preshaw PM, et al. Clinical and microbiological efficacy of chlorine dioxide in the management of chronic atrophic candidiasis: an open study. Int Dent J. 2004; 54:154-158.
- Chapek CW, Reed OK, Ratcliff PA. Reduction of bleeding on probing with oral-care products. Compend Contin Educ Dent. 1995;16:188-192.
- 19. Frascella J, Gilbert R, Fernandez P. Odor reduction potential of a chlorine dioxide mouthrinse. J Clin Dent. 1998;9:39-42.
- Silwood CJ, Grootveld MC, Lynch E. A multifactorial investigation of the ability of oral health care products (OHCPs) to alleviate oral malodour. J Clin Periodontol. 2001;28:634-641.
- 21. Grootveld M, Silwood C, Gill D, et al. Evidence for the microbicidal activity of a chlorine dioxide-containing oral rinse formulation in vivo. J Clin Dent. 2001;12:67-70.
- Sedghizadeh PP, Kumar SK, Gorur A, et al. Identification of microbial biofilms in osteonecrosis of the jaws secondary to bisphosphonate therapy. J Oral Maxillofac Surg. 2008;66:767-775.
- 23. Wirthlin MR, Ahn BJ, Enriquez B, et al. Effects of stabilized chlorine dioxide and chlorhexidine mouthrinses in vitro on cells involved in periodontal healing. J West Soc Periodontol Periodontal Abstr. 2006;54:67-71.
- 24. Harakeh S, Illescas A, Matin A. Inactivation of bacteria by Purogene. J Appl Bacteriol. 1988; 64:459-463.
- 25. Awano S, Gohara K, Kurihara E, et al. The relationship between the presence of periodontopathogenic bacteria in saliva and halitosis. Int Dent J. 2002;52(suppl 3):212-216.
- Johnson P, Yaegaki K, Tonzetich J. Effect of methyl mercaptan on synthesis and degradation of collagen. J Periodont Res. 1996;31:323-329.
- 27. Ratcliff PA, Johnson PW. The relationship between oral malodor, gingivitis, and periodontitis. A review. J Periodontol. 1999;70:485-489.
- Reid IR, Bolland MJ, Grey AB. Is bisphosphonateassociated osteonecrosis of the jaw caused by soft tissue toxicity? Bone. 2007; 41:318-320.
- 29. Kopp WK. Traumatic injury or BON? [Letter] J Am Dent Assoc. 2008;139:16-17.

Continuing Education



Bisphosphonate-Associated Osteonecrosis: Experiences in a Private Practice

POST EXAMINATION INFORMATION

To receive continuing education credit for participation in this educational activity you must complete the program post examination and receive a score of 70% or better.

Traditional Completion Option:

You may fax or mail your answers with payment to Dentistry Today (see Traditional Completion Information on following page). All information requested must be provided in order to process the program for credit. Be sure to complete your "Payment", "Personal Certification Information", "Answers" and "Evaluation" forms, Your exam will be graded within 72 hours of receipt.. Upon successful completion of the post-exam (70% or higher), a "letter of completion" will be mailed to the address provided.

Online Completion Option:

Use this page to review the questions and mark your answers. Return to *dentalCEtoday.com* and signin. If you have not previously purchased the program select it from the "Online Courses" listing and complete the online purchase process. Once purchased the program will be added to your *User History* page where a *Take Exam* link will be provided directly across from the program title. Select the *Take Exam* link, complete all the program questions and *Submit* your answers. An immediate grade report will be provided. Upon receiving a passing grade complete the online evaluation form. Upon submitting the form your *Letter Of Completion* will be provided immediately for printing.

General Program Information:

Online users may login to *dentalCEtoday.com* anytime in the future to access previously purchased programs and view or print "letters of completion" and results.

POST EXAMINATION QUESTIONS

- 1. Bisphosphonate-associated osteonecrosis (BON) can _____.
 - a. be initiated by dental extractions
 - b. be initiated by dental infection
 - c. arise spontaneously
 - d. all of the above

2. Intravenously administered bisphosphonates include _____.

- a. alendronate
- b. residronate
- c. zoledronate
- d. all of the above

3. Orally administered bisphosphonates primarily treat _____.

- a. Paget's disease of bone
- b. multiple myeloma
- c. osteoporosis
- d. all of the above

4. Which of the following is NOT true about bisphosphonates?

- a. They are rapidly metabolized.
- b. They inhibit osteoclast-mediated bone resorption.
- c. They are localized to bone.
- d. Their concentration in bone is maintained for years.
- 5. Until further research validates effective therapy for BON, the most effective approach at this time seems to be _____.
 - a. long-term antibiotic therapy
 - b. maintaining ideal oral hygiene
 - c. surgical resection
 - d. withdrawing the bisphosphonate therapy

6. Chlorine dioxide is _____.

- a. bacteriocidal
- b. fungicidal
- c. viricidal
- d. all of the above

7. Volatile sulfur compounds _____.

- a. are considered primarily responsible for halitosis
- b. arise from the stomach and small intestine
- c. do not cause halitosis
- d. all of the above

8. Stabilized chlorine dioxide mouthwash _____.

- a. causes calculus formation
- b. does not promote development of resistant bacterial species
- c. contains alcohol
- d. stains teeth



PROGRAM COMPLETION INFORMATION

If you wish to purchase and complete this activity traditionally (mail or fax) rather than Online, you must provide the information requested below. Please be sure to select your answers carefully and complete the evaluation information. To receive credit you must answer at least six of the eight questions correctly.

Complete online at: www.dentalcetoday.com

TRADITIONAL COMPLETION INFORMATION:

Mail or Fax this completed form with payment to:

Dentistry Today

Department of Continuing Education 100 Passaic Avenue Fairfield, NJ 07004 Fax: 973-882-3662

PAYMENT & CREDIT INFORMATION:

Examination Fee: \$20.00 Credit Hours: 1.0

Note: There is a \$10 surcharge to process a check drawn on any bank other than a US bank. Should you have additional questions, please contact us at (973) 882-4700.

□ I have enclosed a check or money order.

I am using a credit card.

My Credit Card information is provided below.

American Express Visa MC Discover

PACE

Please provide the following (please print clearly):

Exact Name on Credit Card

Credit Card #

Expiration Date

Signature





PERSONAL CERTIFICATION INFORMATION:

Last Name (PLEASE PRINT CLEARLY OR TYPE)			
First Name			
Profession / Credentials		License Number	
Street Address			
Suite or Apartment Number			
City	State	Zip Code	
Daytime Telephone Number With Area Code			
Fax Number With Area Code			
E-mail Address			

ANSWER FORM:

Please check the correct box for each question below.

1. 🗋 a 🗋 b 🗋 c 🛄 d	5a _b _c _d
2. 🗋 a 🛄 b 🛄 c 🛄 d	6. 🗋 a 🛄 b 🛄 c 🛄 d
3. □ a □ b □ c □ d	7. 🗋 a 🗋 b 🛄 c 🛄 d
4. 🗋 a 🛄 b 🛄 c 🛄 d	<mark>8</mark> . □ a □ b □ c □ d

PROGRAM EVAUATION FORM

Please complete the following activity evaluation questions.

Rating Scale: Excellent = 5 and Poor = 0

Course objectives were achieved.

Content was useful and benefited your clinical practice.

Review questions were clear and relevant to the editorial.

Illustrations and photographs were clear and relevant.

Written presentation was informative and concise.

How much time did you spend reading the activity & completing the test?